Acute Shunt Tubing Fracture: A Rare Complication of Cervical Spinal Manipulation



Fig1A



Fig1B

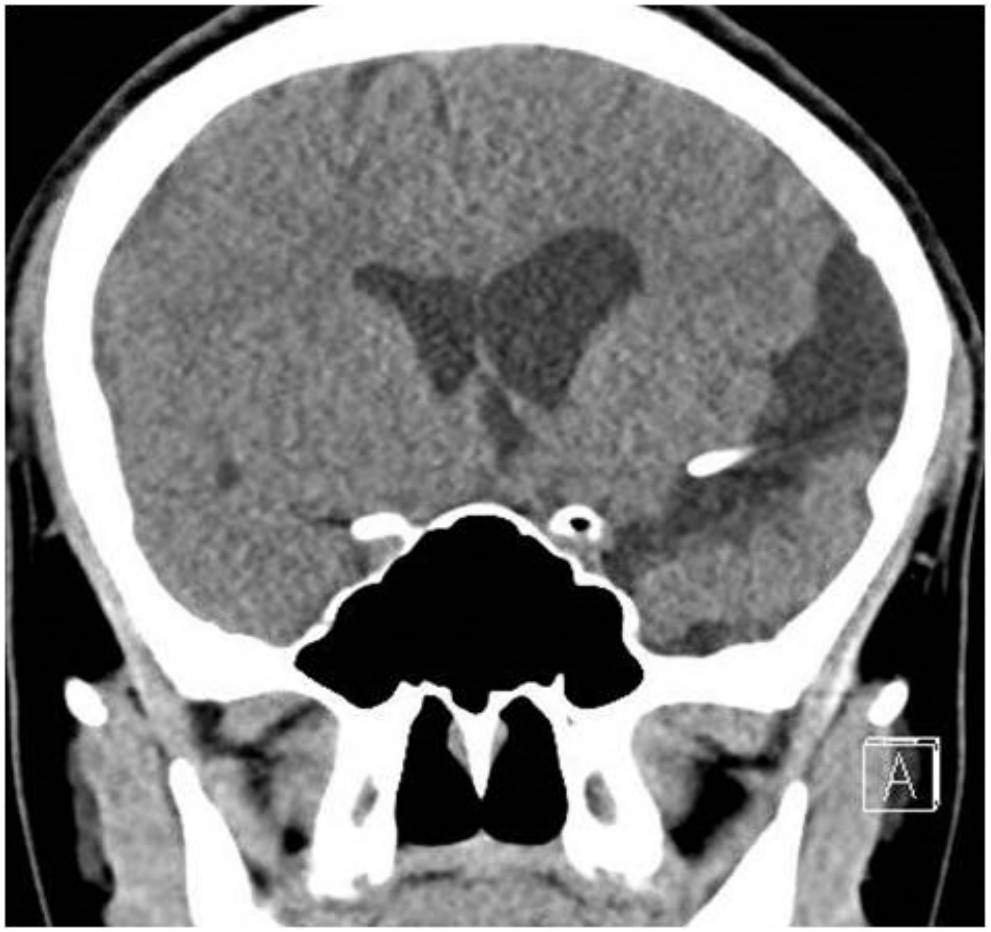


Fig1C



Fig1D



Fig1E